Images in Allergy

Fixed Drug Eruption Related to Cefixime in an Adolescent Case

Ilknur Kulhas Celik, MD^a, Betul Buyuktiryaki, MD^a, Emine Dibek Misirlioglu, MD^a, Ezgi Hasbek, MD^b, and Can Naci Kocabas, MD^c Ankara and Mugla, Turkey

Fixed drug eruption (FDE) is a distinctive type of drug reaction seen on skin or mucous membrane at the same location after administration of the causative drug. FDE lesions are characterized by erythematous patches or bullous patches and

regress with or without hyperpigmentation.² FDE is well recognized with many drugs, including sulfonamides, tetracyclines, dapsone, ampicillin, acetaminophen, aspirin, other nonsteroidal anti-inflammatory drugs, pseudoephedrine, anti-

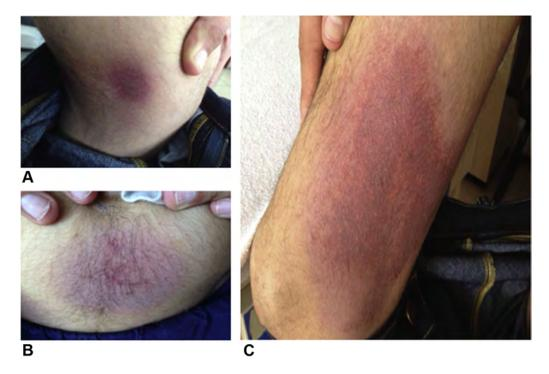

FIGURE 1. Patches that appeared after cefixime use (A) on the upper lateral side of the left popliteal fossa, (B) below the umbilicus, and (C) on the medial area of the right thigh.

convulsants, and oral contraceptives;³ however, cefixime-related FDE is reported only a few in the literature.

A 16-year-old male patient followed by nephrology department with a diagnosis of chronic kidney failure, vesicoureteral reflux, and neurogenic bladder referred to our pediatric allergy department with a complaint of patches on his skin.

He was under treatment with cefixime for urinary tract infection for 4 days. There was no history of any other drug intake before the patches. In the patient's physical examination, an itchy, irregular-bordered, violet-colored 5×8 cm patch under the umbilicus, a red-colored 2×2 cm patch on the lateral side of the left popliteal fossa, and a 12×8 cm patch on the medial area of the right thigh were observed (Figure 1, A-C).

Blood tests were normal, but urine tests revealed 7 leukocytes per high power field. The patient stated that he also used cefixime 3 months ago, which caused similar patches in the same area, and those lesions regressed in 2 to 3 weeks when he

^aDivision of Pediatric Allergy and Immunology, Ankara Child Health and Diseases Hematology Oncology Training and Research Hospital, University of Health Sciences, Ankara, Turkey

^bDepartment of Pediatrics, Ankara Child Health and Diseases Hematology Oncology Training and Research Hospital, University of Health Sciences, Ankara, Turkey ^cDivision of Pediatric Allergy and Immunology, Mugla Sitki Kocman University School of Medicine, Mugla, Turkey

No funding was received for this work.

Conflicts of interest: The authors declare that they have no relevant conflicts of interest.

Received for publication August 21, 2017; revised November 30, 2017; accepted for publication December 11, 2017.

Available online ■■

Corresponding author: Can Naci Kocabas, MD, Division of Pediatric Allergy and Immunology, Department of Children's Health and Diseases, Faculty of Medicine, Mugla Sitki Kocman University, Mugla, Turkey. E-mail: cankocabas@yahoo.com.

J Allergy Clin Immunol Pract 2017; ■: ■-■.

²²¹³⁻²¹⁹⁸

[@] 2017 American Academy of Allergy, Asthma & Immunology https://doi.org/10.1016/j.jaip.2017.12.004

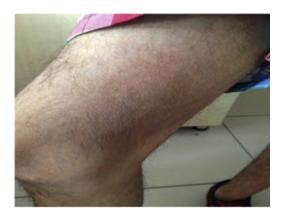

FIGURE 2. Hyperpigmented appearance of the affected area after 3 months of cefixime cessation.

discontinued the drug. Keeping in view the nature of lesions and recurrence of reactions after the use of the same drug, a diagnosis of FDE was made and the patient advised to avoid the use of cefixime. Patch tests were applied to the lesional skin and upper back with cefixime (10% in petrolatum) 6 weeks later; however, the results were negative even though the reaction reactivated after the reuse of the same drug. Patches in the thigh area did not regressed completely after drug cessation and subsided with residual hyperpigmentation (Figure 2).

FDE is a type of delayed hypersensitivity reaction, and intraepidermal CD8+ effector/memory T cells play an important role in reactivation of the localized epidermal lesions that characterizes FDEs.² In a recent Korean study on FDE, antibiotics are the second most common causative drugs for FDE;

however, cefixime-related FDE was not reported in the study. To our knowledge, this is the second case reported in the literature that describes FDE by cefixime use in children.

Based on clinical presentation, the diagnosis of FDE is usually straightforward. Patch tests and oral provocation tests (OPT) can be helpful in identifying the culprit drug. If there is a suspicion of FDE, skin biopsy can be performed. Histologic findings that support the diagnosis of FDE include liquefaction in the basal layer, mixed-type inflammatory cell infiltration involving eosinophils and melanin incontinence, and edema in papillary dermis in the lesional skin.

Andrade et al⁷ reported that the results of patch tests were positive in 40.4% of 21 patients in a 20-year review of patch testing for FDEs. In this report, re-exposure with cefixime after 3 months later induced acute flare on residual lesions; however, patch test results were negative. This result emphasizes the superiority of OPT over patch test in the diagnosis of FDE without generalized lesions.

REFERENCES

- Shear NH, Knowles SR, Sullivan JR, Shapiro L. Cutaneous reactions to drugs. In: Wolff K, Goldsmith LA, Katz SI, editors. Fitzpatrick's Dermatology in General Medicine. 7th ed. New York: McGraw-Hill; 2008:359-60.
- Shiohara T. Fixed drug eruption: pathogenesis and diagnostic tests. Curr Opin Allergy Clin Immunol 2009;9:316-21.
- Emre S, Ahsen H, Aktaş A. Ornidazole-induced fixed drug reaction on sole: case report and review of the literature. Cutan Ocul Toxicol 2017;36:294-6.
- Jung JW, Cho SH, Kim KH, Min KU, Kang HR. Clinical features of fixed drug eruption at a tertiary hospital in Korea. Allergy Asthma Immunol Res 2014;6:415-20.
- Barbaud A, Gonçalo M, Bruynzeel D, Bircher A, European Society of Contact Dermatitis. Guidelines for performing skin tests with drugs in the investigation of cutaneous adverse drug reactions. Contact Dermatitis 2001;45:321-8.
- Diaz L, Ciurea AM. Cutaneous and systemic adverse reactions to antibiotics. Dermatol Ther 2012;25:12-22.
- Andrade P, Brinca A, Gonçalo M. Patch testing in fixed drug eruptions—a 20-year review. Contact Dermatitis 2011;65:195-201.