

Figure 4. Schematic representation of the ischemic injury (a) in the frontal plane, and (b) in the horizontal plane. The arrow points toward the point of maximal ST elevation and away from the point of maximal ST depression

Informed consent: Written informed consent to publication was obtained from the patient.

References

- Fang J, Gara PT. The History and Physical Examination: An Evidence-Based Approach. In: Eugene Braunwald, eds. Braunwald's Heart Disease a Textbook of Cardiovascular Medicine. PA, Elsevier/Saunders; 2015: 3-142.
- Di Diego JM, Antzelevitch C. Acute myocardial ischemia: cellular mechanisms underlying ST segment elevation. J Electrocardiol 2014; 47: 486-90.
- Burton BM, Aras KK, Good WW, Tate JD, Zenger B, MacLeod RS. Image-based modeling of acute myocardial ischemia using experimentally derived ischemic zone source representations. J Electrocardiol 2018; 51: 725-33.
- 4. Ibanez B, James S, Agewall S, Antunes MJ, Bucciarelli-Ducci C, Bueno H, et al.; ESC Scientific Document Group. 2017 ESC Guidelines for the management of acute myocardial infarction in patients presenting with ST-segment elevation: The Task Force for the management of acute myocardial infarction in patients presenting with ST-segment elevation of the European Society of Cardiology (ESC). Eur Heart J 2018; 39: 119-77.
- Lin Y, Xiong D, Wang F, Xu X. Diffuse ST segment depression and ST segment elevation in lead aVR and V1 by left circumflex artery occlusion. J Electrocardiol 2019; 54: 10-12.
- Harhash AA, Huang JJ, Reddy S, Natarajan B, Balakrishnan M, Shetty R, et al. aVR ST Segment Elevation: Acute STEMI or Not? Incidence of an Acute Coronary Occlusion. Am J Med 2019; 132: 622-30.
- Bayés de Luna A, Fiol-Sala M. Electrocardiographic patterns of ischemia, injury and infarction. In: Antoni Bayés de Luna, eds. The Surface Electrocardiography in Ischaemic Heart Disease. Malden, Blackwell Publishing Inc.; 2008: 3–128.
- Walsh B, Grauer K, Tuohy ER, Smith SW. Proximal RCA occlusion producing anterior ST segment elevation, Q waves, and T wave inversion. J Electrocardiol 2018; 51: 511-5.

Address for Correspondence: Dr. Göktuğ Savaş, Dr. Siyami Ersek Göğüs Kalp ve Damar Cerrahisi, Eğitim ve Araştırma Hastanesi, Kardiyoloji Kliniği, İstanbul-*Türkiye* Phone: +90 505 265 88 05 E-mail: goktug_savas@hotmail.com ©Copyright 2020 by Turkish Society of Cardiology - Available online at www.anatoljcardiol.com D0I:10.14744/AnatolJCardiol.2020.48596



Atypical localization, atypical clinical course, unexpected age: Myxoma

🕩 Hande İştar

Department of Cardiovascular Surgery, Faculty of Medicine, Muğla Sıtkı Koçman University; Muğla-*Turkey*

Introduction

The incidence of cardiac tumors in infants and the pediatric population is 0.08% (1). Rhabdomyoma is the most common tumor in the neonatal period (1, 2). However, myxoma is the most common primary tumor that is frequently localized in the left atrium in the adult population. The incidence of myxoma in the pediatric population is 20.2%. In fact, myxoma equally affects both atria during the pediatric ages (3).

Case Report

Our patient was born at the age of 32 weeks via elective cesarean section. She was followed-up in the neonatal intensive care unit for one month because of prematurity complications. After one month without any symptoms after discharge, she was

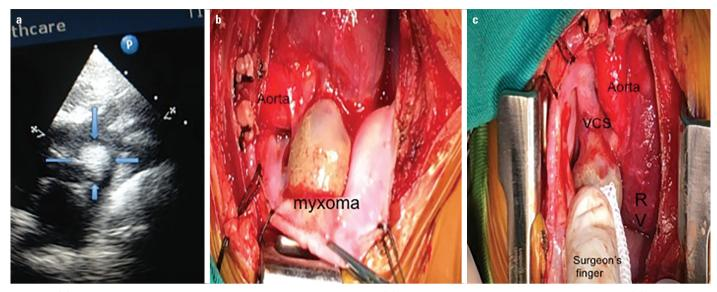

Figure 1. (a) Preoperative echocardiographic view of the cardiac myxoma. (b) The myxoma originating from the right atrium. (c) The myxoma adjacent to the sinus node and right coronary artery

admitted to our hospital with dyspnea. It was not found cyanosis or embolism of the extremities. The echocardiogram showed a massive pericardial effusion and a mass next to the right atrium. Additionally, 50 cc of hemorrhagic effusion was obtained via pericardiocentesis. Control echocardiography revealed that the mass was 2×3 cm in size, homogeneous, spherical, hyperechoic and located next to the right atrium, but there was no evidence of compression (Fig. 1a). No additional congenital heart anomaly was found. Under indomethacin treatment, massive effusion reoccurred and two additional pericardiocentesis were performed. No infectious agent in the effusion material was found.

The mass was explored via median sternotomy. It originated from the right atrial appendix, protruding externally without any peduncle formation. It was solid, avascular, ovoid, yellowish and $2\times3\times3$ cm in size (Fig. 1b). Because of the localization near the sinus node and right coronary artery (Fig. 1c), we decided to resect it by using cardiopulmonary bypass. Aortic and selective venous cannulations were performed; after the cardiac arrest at 34°C, the mass was completely resected without any damage to the adjacent structures. There was no thrombus in the right atrium and the cavity was adequate. Thereafter, the atrium was closed using primary suturing (Fig. 2a). The cross-clamping time was 15 minutes and spontaneous sinus rhythm was obtained. The bypass duration was 45 minutes. The patient was extubated postoperatively after three hours, and she did not require any inotropic agent.

Macroscopic pathological examination revealed that the mass was semi-hard, gelatinous, friable and yellow-brown in color (Fig. 2b, 2c). Additionally, microscopic examination found that the myxoma cells were surrounded by myxoid stroma and collagen-rich stroma material. There were no atypical cells, pleomorphism or atypical mitose. The immunohistochemistry of desmin was negative (Fig. 2d). During the clinical course, there was neither pericardial effusion nor arrhythmia. After a month, there was no occurrence of pericardial effusion (Fig. 2e).

Discussion

Most cardiac masses can be detected via fetal echocardiography. Adverse hemodynamic effects can be easily observed with a close follow-up. In this case, the mother did not receive a suitable obstetric follow-up. Additionally, the asymptomatic baby was not examined while being in the neonatal care unit. Therefore, the diagnosis was discovered with the presentation of cardiac tamponade. In the neonatal period, every resectable cardiac mass that is still causing symptoms should be resected (3). Primary intracardiac tumors in the neonatal period are rhabdomyoma, fibroma, myxoma, teratoma and hemangioma (2). Our patient had cardiac myxoma, which is very rare in childhood but frequent in adult patients. For all ages, myxoma generally originates from the interatrial septum but can be present in every heart chamber, especially in the left atrium. There may be an occurrence of blood flow obstruction and embolic processes. Occasionally, extracardiac myxomas are observed in the right ventricular epicardium, superior or inferior vena cava, femoral vein, as well as in head and neck as odontologic tumors. In very rare cases, intracardiac localization is observed in the Eustachian valve (4, 5). Myxomas are semisolid masses rather than fibromas (2).

In our case, although the myxoma originated from the right atrial appendix and did not compress any cardiac structure, it was too large for a low-birth-weight baby. The indications for surgery were the life-threatening cardiac tamponade and recurrent pericardial effusion that were refractory to medical and interventional therapies.

Our female patient confirms that there is a higher prevalence of myxoma in females.

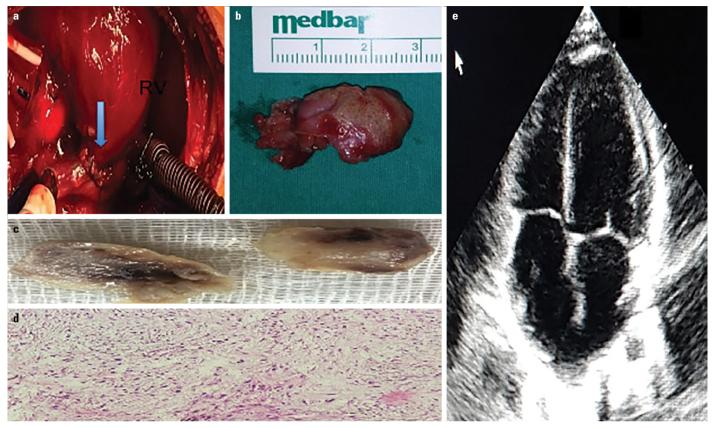

Figure 2. (a) Right atrium after the resection of the myxoma. (b) Macroscopic view. (c) Gelatinous and friable features. (d) Microscopy with hematoxylin and eosin staining. (e) Echocardiography on postoperative day 30

As far as we know, our patient is the second in the literature to undergo surgery at the weight of 2.75 kg with cardiopulmonary bypass for myxoma unexpectedly originating from the right atrial appendix. Besides her low weight, at the corrected age of 40 weeks, she is the second youngest patient to undergo surgery for myxoma (6).

Conclusion

After the diagnosis of the unexpected mixoma in a low-birthweight infant, resection of the tumor, close to the important structures as right coronary artery and the sinus node, was challenging. To aviod the damage and postoperative complications in infants, the resection of tumors as such in our case, should be performed using cardiopulmonary bypass process.

Acknowledgement: I would thank to my collegues, Onur Doyurgan, Osman Akdeniz, Kıymet Çelik, Aylin Erkul and Alper Akın for their support during the process of diagnosis, surgery and postoperative care in Gazi Yaşargil Training Research Hospital, Diyarbakır, Turkey. This case was published in 17th National Congress of Pediatric Cardiology and Pediatric Heart Surgery in 2018, Turkey.

Informed consent: Informed consent was signed and given by the patient's parents.

References

- Kwiatkowska J, Wałdoch A, Meyer-Szary J, Potaż P, Grzybiak M. Cardiac tumors in children: A 20-year review of clinical presentation, diagnostics and treatment. Adv Clin Exp Med 2017; 26: 319-26.
- Nair A, Rajesh GN, Sajeev CG. Functional tricuspid stenosis: a rare presentation of suspected rhabdomyoma as congenital cyanotic heart disease. Cardiol Young 2017; 27: 808-11. [CrossRef]
- 3. Padalino MA, Vida VL, Boccuzzo G, Tonello M, Sarris GE, Berggren H, et al. Surgery for primary cardiac tumors in children: early and late results in a multicenter European Congenital Heart Surgeons Association study. Circulation 2012; 126: 22-30. [CrossRef]
- 4. Spirito R, Dainese L, Polvani G, Zanobini M, Porqueddu M, Varesi C, et al. Extracardiac myxoma: an unusual right ventricular epicardial location. J Thorac Cardiovasc Surg 1997; 114: 672-4. [CrossRef]
- 5. Sabzi F, Nasiri B. Myxoma of the superior vena cava origin presented as a right atrial mass. J Tehran Heart Cent 2013; 8: 202-4.
- Ríos JC, Chávarri F, Morales G, Vera L, Adrianzén M, Abarca A, et al. Cardiac myxoma with prenatal diagnosis. World J Pediatr Congenit Heart Surg 2013; 4: 210-2. [CrossRef]

Address for Correspondence: Dr. Hande İştar, Muğla Sıtkı Koçman Üniversitesi Tıp Fakültesi, Kalp ve Damar Cerrahisi Anabilim Dalı, Muğla-*Türkiye* Phone: +90 530 405 71 10 E-mail: handeistar@yahoo.com ©Copyright 2020 by Turkish Society of Cardiology - Available online at www.anatoljcardiol.com D0I:10.14744/AnatolJCardiol.2020.78346

