ORIGINAL PAPER



Overcoming the Challenge; *In Vivo* Efficacy of Miltefosine for Chronic Cutaneous Leishmaniasis

Varol Tunalı^{1,2} · Mehmet Harman³ · İbrahim Çavuş⁴ · Cumhur Gündüz⁵ · Ahmet Özbilgin⁴ · Nevin Turgay²

Received: 22 July 2020 / Accepted: 15 September 2020 © Witold Stefański Institute of Parasitology, Polish Academy of Sciences 2020

Abstract

Background Cutaneous Leishmaniasis (CL) is the most common form of leishmaniasis. CL can be divided into two major groups: acute CL (ACL) and chronic CL (CCL). The aim of this study is to compare the efficacy of miltefosin and pentavalent antimony compounds *in vivo* with the CCL patient samples.

Materials Three study groups were formed, each consisting of five male Mus musculus (Balb/C) mice. In this model, promastigotes from the culture of a CCL patient were utilized. 100 μ L *L. tropica* promastigote suspension with a density of 10⁸ promastigotes/ml were injected into the hint-right footpad of each experimental animal intradermally. Footpads of the mice were measured every two weeks until 24th week. From the 13th week, miltefosin 50 mg/kg/day was administered orally using gavage for 21 days, Meglumin antimoniate (MA) was administered by intramuscular (IM) injection daily for 21 days at 50 mg/kg/day and saline was administered IM for 21 days for the miltefosine, MA and control group, respectively.

Results The footpad measurements of the miltefosine group were lower than the control group statistically. Between the MA group and the miltefosine group and MA group and the control group, there was no statistically significant difference. Giemsa stained slides revealed amastigotes in one, two and all of the slides for the miltefosine, MA and control group, respectively. Molecular tests were performed with the Rotor-Gene device and *L. tropica* consistent peaks were obtained in one of the miltefosine group, four in the MA group and all mice in the control group.

Conclusions Demonstration of both clinical and laboratory improvement in four of the five experimental animals provides strong evidence that miltefosine is an effective drug in the treatment of CCL. In the literature, no clinical or laboratory studies using miltefosine have been performed with CCL patients only.

Keywords Cutaneous leishmaniasis · Drug resistance · Animal model · Turkey

Varol Tunalı varoltunali@gmail.com

- ¹ Department of Emergency Medicine, Faculty of Medicine, Muğla Sıtkı Koçman University, Muğla, Turkey
- ² Department of Parasitology, Ege University, Faculty of Medicine, İzmir, Turkey
- ³ Department of Dermatology, Dicle University, Faculty of Medicine, Diyarbakır, Turkey
- ⁴ Department of Parasitology, Celal Bayar University, Faculty of Medicine, Manisa, Turkey
- ⁵ Department of Medical Biology, Ege University, Faculty of Medicine, İzmir, Turkey

Introduction

According to the World Health Organisation's (WHO) list of neglected diseases, Leishmaniasis is the second parasitic disease that causes the highest number of deaths in the World after malaria. Cutaneous Leishmaniasis (CL) is the most common form of leishmaniasis and is one of the few infectious diseases of increasing incidence due to conflict and environmental factors [1]. Recently, the disease has reached hyperendemic levels in conflict zones in the Syrian Arab Republic, Iraq, and Afghanistan, also affecting refugees from these regions [2]. Although many cutaneous syndromes associated with CL have been identified, the most common form is localized CL. However, there are other forms of CL; leishmaniasis recidivans, lupoid leishmaniasis, diffuse cutaneous leishmaniasis, and mucosal leishmaniasis [3, 4]. CL, which does not cause fever or general symptoms, usually with one or more long-term skin lesions, can be divided into two major groups: acute CL (ACL) and chronic CL (CCL). CL lesions are called CCL if they do not heal by treatment or spontaneously within 2 years. Lupoid leishmaniasis and leishmaniasis recidivans are chronic forms of CL, usually with broader involvement in the face and aesthetically wounding forms of CL [5].

Antimony compounds, which have been used as the gold standard treatment option for many years in the treatment of cutaneous leishmaniasis, can be administered by systemic or intra-lesion injection by parenteral route. Although an increasing number of resistant cases have paved the way for alternative treatment methods such as amphotericin-B, the treatment of amphotericin-B has led to the search for treatment alternatives, because of the risk of developing serious hepatotoxicity, the need for hospitalization and very high costs. At this point, miltefosine, which has been used safely in VL patients for a long time until some reports of drug resistance from India and Brazil, stands out as an important and valuable treatment alternative in the CCL patient group where treatment difficulties are most evident [6–8].

The purpose of an in-vivo model of CL is to investigate the parasitic basis of human disease and use this information in pharmaceutical studies to prevent the increased risk of infection in the human population. This model can then be used to develop and evaluate new potential anti-leishmanial compounds, options of immunotherapy, therapeutic vaccines [9, 10].

This study aims to compare the efficacy of miltefosine and pentavalent antimony compounds for the CCL patient group, *in vivo* with a BALB/C mouse model.

Materials and Methods

Patient Information and Sampling

The CCL patient was a 22 year old female with a lesion stretching from the tip of her nose to her right cheek including the naso-labial sulcus. The lesion was a hemorrhagic crusted erosion that lasted for more than a year. To collect the sample, the healthy skin around the scar was wiped with 70% ethanol and 0.2–0.5 ml of saline solution was injected to the margin of the lesion and then re-aspirated.

Parasite cultivation:

The parasite previously isolated from a CCL patient living in Turkey was stored in liquid nitrogen after cryopreservation and was included in this study. The strain stored in a liquid nitrogen tank was placed in a 37 °C water bath for 5 min after it was removed from the tank. After the viability controls and cell counting with the Thoma slide, the thawed amastigotes were cultivated in media. 10% FCS, 200 U penicillin/ml, and 0.2 mg/ml streptomycin were added to the commercially supplied RPMI-1640 medium prior to use and 5 ml of this mix were dispensed in 25 ml flasks. Cultured flasks were incubated in a 25 °C incubator. The media were monitored for the proliferation of promastigotes and a 10 ml promastigote-containing medium was obtained by adding fresh medium every 2–3 days.

A bi-phasic modified Novy-McNeal-Nicolle (NNN) medium called Enriched NNN medium was utilized for cultivation purposes because of the difficulty of cultivating CCL causing Leishmania strain. The Enriched NNN medium was procured by adding cow milk and cow liver extract to the NNN medium as described previously [11].

Molecular Methods

DNA isolation from the isolates was performed with the High Pure PCR Template Preparation Kit (Roche Diagnostics GmbH, Mannheim, Germany).

Old World species-specific primers and probes were used for the real-time ribosomal internal transcribed spacer 1 (ITS-1)-PCR method [12]. ITS-1 region of Leishmania parasites separating genes encoding ssu rRNA and 5.8S rRNA, forward primer; 5'-CTGGATCATTTTCCGATG -3', reverse primer; 5'-GAAGCCAAGTCATCCATCGC-3 ' primers were amplified using the LightCycler-FastStart DNA Master mix using the following specific probes;

Probe 1: *CCGTTTATACAAAAAATATACGGCGTTTCG GTTT*—FL.

Probe 2: LC640-*GCGGGGTGGGTGCGTGTGTG*—PH [12].

A reaction mixture of 25 μ L was prepared for the realtime PCR test; 1.5 μ L H20 (PCR grade water), 1 μ L Forward Primer, 1 μ L Reverse Primer, 0.5 μ L Probe 1, 0.5 μ L Probe 2, 12.5 μ L QuantiTect Probe PCR Kit Master mix (Qiagen GmbH, Hilden, Germany) and 5 μ L of genomic DNA samples were used.

The thermal profile determined for the detection of Leishmania species separation (*L. tropica, L. infantum* and *L. major*); denaturation, amplification, melt curve analysis and cooling steps are pre-registered as working protocols in the program of Rotor-Gene (Qiagen GmbH, Hilden, Germany).

Animal Models

For this purpose, three study groups were formed, each consisting of 5 male Mus musculus (Balb/C) mice. In this model, previously cultivated promastigotes were used. Following the introduction of the promastigotes into the logarithmic phase during the amplification step, $100 \ \mu L L$. *tropica* promastigote suspension with a density of 10^8 promastigotes/ml was injected into the rear-right footpad of each experimental animal intradermally. Lesion development was

monitored for 24 weeks after inoculation regularly every two weeks because of the slow progression of the lesions (Fig. 1). Meglumine antimoniate (Chem-ImpexTM), (MA) and miltefosine (BOC SciencesTM) stock solutions (10 mM) were prepared in PBS, and subsequent dilutions were performed in culture media. Stock solutions were kept at – 20 °C and both drugs were prepared daily before the treatment. From the 13th week following the date of inoculation, the following treatment scheme was applied;

- Miltefosine group: Miltefosine 50 mg/kg/day, prepared in 1×PBS (100 μl suspension) daily for 21 days, administered using oral gavage
- Meglumine antimoniate group: MA a pentavalent antimony compound, is administered by intramuscular (IM) injection daily with a dose of 100 µl for 21 days at 50 mg/kg/day, dissolved in PBS.
- 3. Control group: Saline was administered IM for 21 days.

Lesion size measurements were made every 2 weeks during and after treatment, and animals were sacrificed at the end of the 12th week after treatment onset (24th week following infection). Giemsa stained smears prepared from samples taken from the lesion area of sacrificed animals were examined directly under the microscope. The infected foot was kept in 70% alcohol for a while and after aseptic conditions were obtained, the excised tissue was crushed with glass mortar and tissue suspensions were obtained by taking care to preserve the cellular structures in glass tubes containing PBS. The liver, spleen, and lymph nodes were also suspended together. Prepared tissue suspensions were cultivated in the Enriched NNN media and real-time ITS-1 PCR method was applied.

Statistical Analysis

SPSS 22.0 (Chicago, USA) package program was used for statistical evaluation of the data. The suitability of the variables in the study to the normal distribution was evaluated by the Kolmogorov–Smirnov test. The significance of the difference between the measurement variables matching normal distribution was determined by one-way variance analysis (One-Way ANOVA). The significance of the difference between the variables not conforming to normal distribution was evaluated by the Kruskal–Wallis test. Multiple comparisons with posthoc tests were obtained for variables with significant differences between the groups that did not fit the normal distribution. For statistical analyzes, p < 0.05 was considered significant.

Results

Genotyping of the isolate as described in the methods section revealed *L. tropica* strain.

Compared to the initial size, it was observed that the footpads of the mice in the first 8 weeks were regularly swelling, but from the 10th week till 14th, swelling of the footpads were more prominent. The measurements of the footpads obtained in the first 12 weeks did not differ significantly

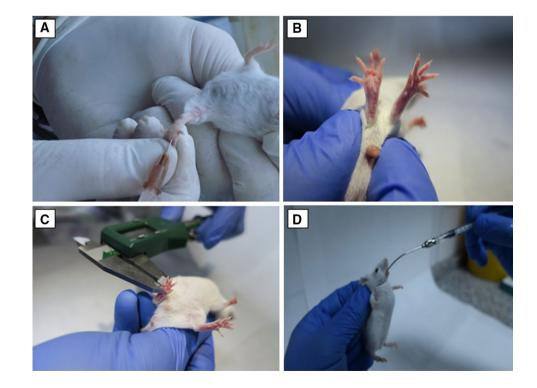

Fig. 1 a Inoculation of promastigotes to mice's footpads. b Infected footpad of a BALB/C mouse. c Measurement of mice footpads. d Administration of miltefosine using oral gavage technique between the groups. From the 14th week onwards, the footpad measurements of the miltefosine group were significantly lower than those in the control group; p = 0.002, p = 0.001, p = 0.004, p = 0.001, p = 0.001, respectively. No statistically significant difference was found between the miltefosine group and the MA group and between the MA group and the control group in terms of footpad measurements (Fig. 2).

Examination of the Giemsa stained slides prepared from the miltefosine group mice's footpads revealed amastigotes in one of the slides. In the MA group, amastigotes were observed in two slides, and amastigotes were observed in all samples in the control group (Table 1).

In cultures prepared from tissue swabs from the incision site and tissue suspensions of the foot; promastigotes were present in one, four, and all of the culture media in the miltefosine group, MA group, and the control group, respectively (Table 1).

Molecular tests were performed with the Rotor-Gene device using prepared tissue suspensions and *L. tropica* consistent peaks were obtained in one of the miltefosine group, four in the MA group and all mice in the control group (Fig. 3).

 Table 1
 Performance of each diagnostic method for each group of mice

Diagnostic method	Animal group		
	Direct micros- copy	Enriched medium	Real time PCR
Miltefosine group	1	1	1
MA group	2	4	4
Control group	5	5	5

Discussion

Drug resistance refers to all processes that is related to leishmania parasite's partial or non-responsiveness to a previously effective drug. In human infections, this may be due to the patient's non-response to treatment or the occurrence of relapses after treatment or in the form of different presentations as seen in CCL. Treatment success is influenced by host factors such as immune status, nutrition, age, and sex, as well as the pharmacokinetic properties of the drugs involved [13, 14].

In the literature, there are reports of infection development in the footpads of the mice, from 7 days to 12 weeks before the initiation of treatment and in different publications treatment initiation is planned based on the measurements of the lesions [9, 15]. In our study, the reasons for

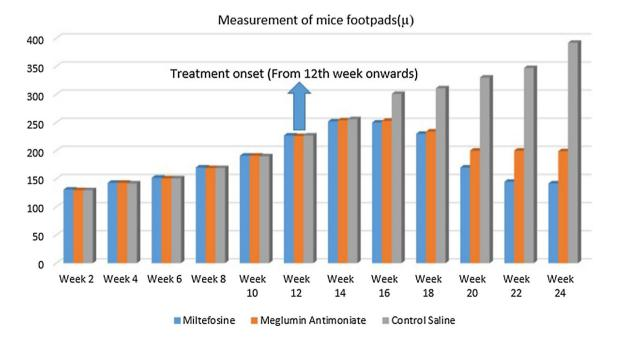

Fig. 2 Graphical demonstration of mice footpad measurements before and after treatment. The treatment of the mice starts on the 12th week and continue till the 24th week

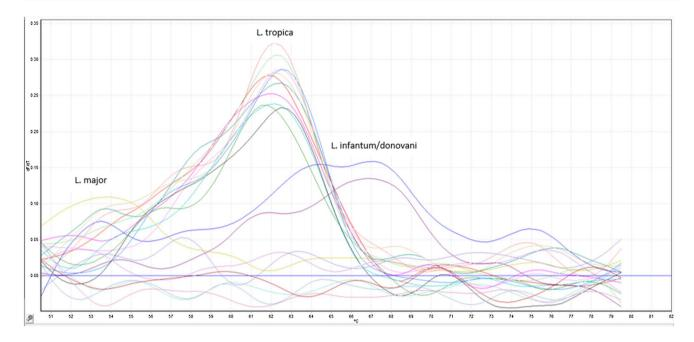

Fig. 3 Positive Real-time PCR melting curve analysis results of all the infected BALB/C mice after 24 weeks. Each piques of the differentially colored curves represent the above labeled strains of leishmania. The curves at the bottom represent the negative samples and negative control

determining the lesion development period as 12 weeks are; the late onset of lesions in CCL patients and the observation of reproductive dynamics of parasites in culture media as being significantly slower compared to other isolates. At this point, 12 weeks of infection formation process was preferred to eliminate possible infection development problems.

Most of the studies conducted with miltefosine are from South America and with the patients infected with *L. braziliensis* [16–18]. In a clinical study from the Netherlands, treatment outcomes of two CL cases infected with *L. major* and *L. infantum* were evaluated [19]. Another study comparing miltefosine and glucantime efficacy with *L. major*-infected CL patients in Iran, both treatment and posttreatment outcomes were similar, miltefosine tolerance was good except for mild gastrointestinal system (GIS) side effects [20].

Although there are studies investigating the efficacy of miltefosine on *L. tropica in vitro* [21, 22], *in vivo* and clinical studies with *L. tropica* are limited. An *in vitro* study investigating the efficacy of miltefosine for pentavalent antimonial resistant *L. tropica* isolates in Turkey found out that these resistant L. tropica strains were susceptible to miltefosine [23]. To the best of our knowledge, there are just two case reports from Canada and the UK for oral miltefosine treatment in patients who have been shown to have *L. tropica* infection by genotyping [24, 25].

The development of the leishmania scar was monitored by regular footpad measurements to establish an appropriate model of the CCL clinic. Quantitative evaluation of local infection is provided this way. Regular measurements for 24 weeks from the onset of infection have provided important data for the clinical follow-up of the infection as well as the treatment and subsequent process. We observed a cessation of footpad swelling on the 16th week and decline of the footpad sizes from the 18th week onwards for the drug administered mice. However, we observed a faster decline in the miltefosine-treated group than the MA-treated group. Additionally, in the MA group, the reduction in lesion size almost ceased after 20 weeks. Compared to these, the mice in the control group were observed to have a progressive lesion size. These data provide ampirical evidence of the treatment outcomes.

The positive results obtained from the visceral organs of all mice with positive PCR results were significant in terms of reflecting the character of the CCL isolate or demonstrating that the isolate has the potential of visceralization in mouse models. The possibility of visceralization should be kept in mind in CCL patients and the presence of visceralization should be investigated with further studies in this patient group.

The difference between the treated groups can be attributed to several different variables. There is a possibility that the isolate used to establish in-vivo models has developed resistance as a result of repeated treatment with MA. Since MA is administered in accordance with all national and international guidelines, the possibility of incomplete or inadequate treatment is also invalid [8, 26].

In the miltefosine-treated group, only one mouse showed a relatively slower regression of the lesion, and only one mouse was positive in real-time PCR tests. PCR tests were negative in the remaining four mice, and after a positive result in only one mouse, the test was repeated to exclude the possibility of contamination, but the control was also positive. This condition may be due to the oral gavage administration of miltefosine. There may be application-related errors in certain points of treatment, or the experimental animal may have vomitted the drug for various reasons. Also, it should be kept in mind that the drug administered to the experimental animal may have reduced efficacy as a result of pharmacokinetic mechanisms originating from the animal. That is to say, there is also the possibility that conditions such as infection, malnutrition, metabolic pathologies that may adversely affect the mouse immune system may have developed at any point during the 24-week experimental period [27].

Conclusions

In this study, in-vivo drug efficacy is evaluated on a leishmania isolate from a CCL patient. For this purpose, we compared MA, the most commonly used anti-leishmanial drug in our country and the world, with miltefosine, a new and remarkable anti-leishmanial agent in terms of its low side effect profile, ease of use and cost.

Demonstration of both clinical and laboratory improvement in four of the five mice provides strong evidence that miltefosine is an effective drug in the treatment of CCL. In the literature, no clinical or laboratory studies using miltefosine have been performed with CCL patients only. To solve the treatment problems encountered in this special patient group, we conclude that miltefosine may be one of the first drugs that should be considered for the treatment of CCL patients. Considering the results of this study, further clinical studies with miltefosine will reveal valuable data.

Acknowledgements The authors would like to thank Ege University Research Funds for funding this research, and 'Parasite Bank' in Celal Bayar University Faculty of Medicine for keeping and supplying the isolates.

Funding This project was supported by Research Funds of Ege University with the Project no: 17-TIP-017.

Compliance with Ethical Standards

Ethical Approval This study was approved by the Celal Bayar University Local Ethical Committee for Laboratory Animals (No: 77.637.435-55-27.09.2016).

References

1. Karimkhani C, Wanga V, Coffeng LE, Naghavi P, Dellavalle RP, Naghavi M (2016) Global burden of cutaneous leishmaniasis: a cross-sectional analysis from the Global Burden of Disease Study 2013. Lancet Infect Dis 16:584–591. https://doi.org/10.1016/ \$1473-3099(16)00003-7

- Du R, Hotez PJ, Al-Salem WS, Acosta-Serrano A (2016) Old world cutaneous leishmaniasis and refugee crises in the Middle East and North Africa. PLoSNegl Trop Dis 10:e0004545. https:// doi.org/10.1371/journal.pntd.0004545
- Abuzaid AA, Abdoon AM, Aldahan MA, Alzahrani AG, Alhakeem RF, Asiri AM et al (2017) Cutaneous leishmaniasis in Saudi Arabia: a comprehensive overview. Vector Borne Zoonotic Dis 17:673–684. https://doi.org/10.1089/vbz.2017.2119
- Reithinger R, Dujardin J-C, Louzir H, Pirmez C, Alexander B, Brooker S (2007) Cutaneous leishmaniasis. Lancet Infect Dis 7:581–596. https://doi.org/10.1016/S1473-3099(07)70209-8
- Hotez PJ, Velasquez RM, Wolf JE (2014) Neglected tropical skin diseases: their global elimination through integrated mass drug administration? JAMA Dermatology 150:481–482. https://doi. org/10.1001/jamadermatol.2013.8759
- Ponte-Sucre A, Gamarro F, Dujardin J-C, Barrett MP, López-Vélez R, García-Hernández R et al (2017) Drug resistance and treatment failure in leishmaniasis: a 21st century challenge. PLoSNegl Trop Dis 11:e0006052. https://doi.org/10.1371/journ al.pntd.0006052
- Mathers CD, Ezzati M, Lopez AD (2007) Measuring the burden of neglected tropical diseases: the global burden of disease framework. PLoSNegl Trop Dis 1:e114. https://doi.org/10.1371/journ al.pntd.0000114
- World Health Organization. Leishmaniasisn.d.https://www.who. int/leishmaniasi/en/.
- García Bustos MF, Barrio A, Prieto GG, de Raspi EM, Cimino RO, Cardozo RM et al (2014) In vivo antileishmanial efficacy of miltefosine against *Leishmania (Leishmania) amazonensis*. J Parasitol 100:840–847. https://doi.org/10.1645/13-376.1
- Coelho AC, Trinconi CT, Costa CHN, Uliana SRB (2014) In vitro and in vivo miltefosine susceptibility of a Leishmaniaamazonensis isolate from a patient with diffuse cutaneous leishmaniasis. PLoSNegl Trop Dis 8:e2999. https://doi.org/10.1371/journ al.pntd.0002999
- Özbilgin A, Çulha G, Uzun S, Harman M, Topal SG, Okudan F et al (2016) Leishmaniasis in Turkey: first clinical isolation of *Leishmania major* from 18 autochthonous cases of cutaneous leishmaniasis in four geographical regions. Trop Med Int Heal. https://doi.org/10.1111/tmi.12698
- Toz SO, Culha G, Zeyrek FY, Ertabaklar H, Alkan MZ, Vardarlı AT et al (2013) A real-time ITS1-PCR based method in the diagnosis and species identification of leishmania parasite from human and dog clinical samples in Turkey. PLoSNegl Trop Dis 7:e2205. https://doi.org/10.1371/journal.pntd.0002205
- Wakelin D (1989) Nature and nurture: overcoming constraints on immunity. Parasitology 99(Suppl):S21–35
- Morrone A, Pitidis A, Pajno MC, Dassoni F, Latini O, Barnabas GA et al (2011) Epidemiological and geographical aspects of leishmaniasis in Tigray, northern Ethiopia: a retrospective analysis of medical records, 2005–2008. Trans R Soc Trop Med Hyg 105:273–280. https://doi.org/10.1016/j.trstmh.2011.02.003
- Coelho AC, Trinconi CT, Costa CHN, Uliana SRB (2014) In vitro and in vivo miltefosine susceptibility of a leishmaniaamazonensis isolate from a patient with diffuse cutaneous leishmaniasis. PLoS-Negl Trop Dis 8:1–11. https://doi.org/10.1371/journal.pntd.00029 99
- Soto J, Arana BA, Tolado J, Rizzo N, Vega JC, Diaz A et al (2004) Miltefosine for new world cutaneous leishmaniasis. Clin Infect Dis 38:1266–1272. https://doi.org/10.1086/383321
- Monge-Maillo B, López-Vélez R, Saravolatz LD (2015) Miltefosine for visceral and cutaneous leishmaniasis: drug characteristics and evidence-based treatment recommendations. Clin Infect Dis 60:1398–1404. https://doi.org/10.1093/cid/civ004

- Soto J, Rea J, Balderrama M, Toledo J, Soto P, Valda L et al (2008) Efficacy of miltefosine for Bolivian cutaneous leishmaniasis. Am J Trop Med Hyg 78:210–211
- Dorlo TPC, van Thiel PPAM, Schoone GJ, Stienstra Y, van Vugt M, Beijnen JH et al (2011) Dynamics of parasite clearance in cutaneous leishmaniasis patients treated with miltefosine. PLoSNegl Trop Dis 5:e1436. https://doi.org/10.1371/journal.pntd.0001436
- Mohebali M, Fotouhi A, Hooshmand B, Zarei Z, Akhoundi B, Rahnema A et al (2007) Comparison of miltefosine and meglumineantimoniate for the treatment of zoonotic cutaneous leishmaniasis (ZCL) by a randomized clinical trial in Iran. Acta Trop 103:33–40. https://doi.org/10.1016/j.actatropica.2007.05.005
- Escobar P, Matu S, Marques C, Croft SL (2002) Sensitivities of Leishmania species to hexadecylphosphocholine (miltefosine), ET-18-OCH(3) (edelfosine) and amphotericin B. Acta Trop 81:151–157
- 22. RezaeiRiabi T, Sharifi I, MiraminMohammadi A, Khamesipour A, Hakimi PM (2013) Evaluation of a possible synergistic effect of meglumineantimoniate with paromomycin, miltefosine or allopurinol on in vitro susceptibility of leishmaniatropica resistant isolate. Iran J Parasitol 8:396–401
- Özbilgin A, Çavuş İ, Kaya T, Yıldırım A, Harman M (2020) Comparison of in vitro resistance of wild leishmania isolates, which are resistant to pentavalent antimonial compounds, against drugs

used in the treatment of leishmaniasis. TurkiyeParazitolojiiDerg 44:12–16. https://doi.org/10.4274/tpd.galenos.2019.6661

- Keynan Y, Larios OE, Wiseman MC, Plourde M, Ouellette M, Rubinstein E (2008) Use of oral miltefosine for cutaneous leishmaniasis in Canadian soldiers returning from Afghanistan. Can J Infect Dis Med Microbiol 19:394–396
- Killingley B, Lamb LEM, Davidson RN (2009) Miltefosine to treat cutaneous leishmaniasis caused by *Leishmania tropica*. Ann Trop Med Parasitol 103:171–175. https://doi.org/10.1179/13648 5909X398177
- Prevention C-C for DC and CDC—Leishmaniasis—Resources for health Professionals 2017
- 27. Tuntland T, Ethell B, Kosaka T, Blasco F, Zang R, Jain M et al (2014) Implementation of pharmacokinetic and pharmacodynamic strategies in early research phases of drug discovery and development at novartis institute of biomedical research. Front Pharmacol. https://doi.org/10.3389/fphar.2014.00174

Publisher's Note Springer Nature remains neutral with regard to jurisdictional claims in published maps and institutional affiliations.